**Fig 11. Mesangial pattern, IF**



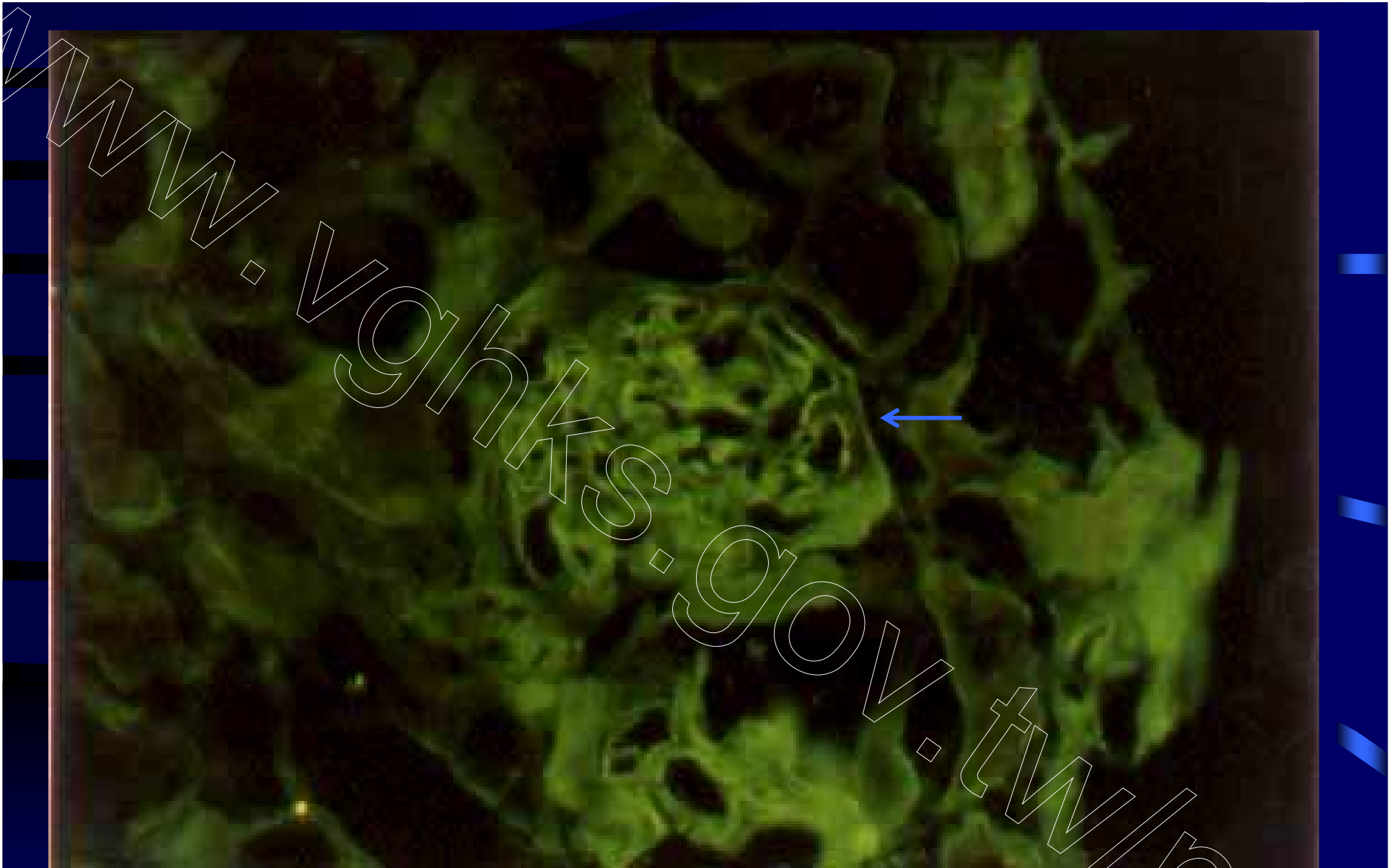

**Fig 12. Linear pattern, IF**



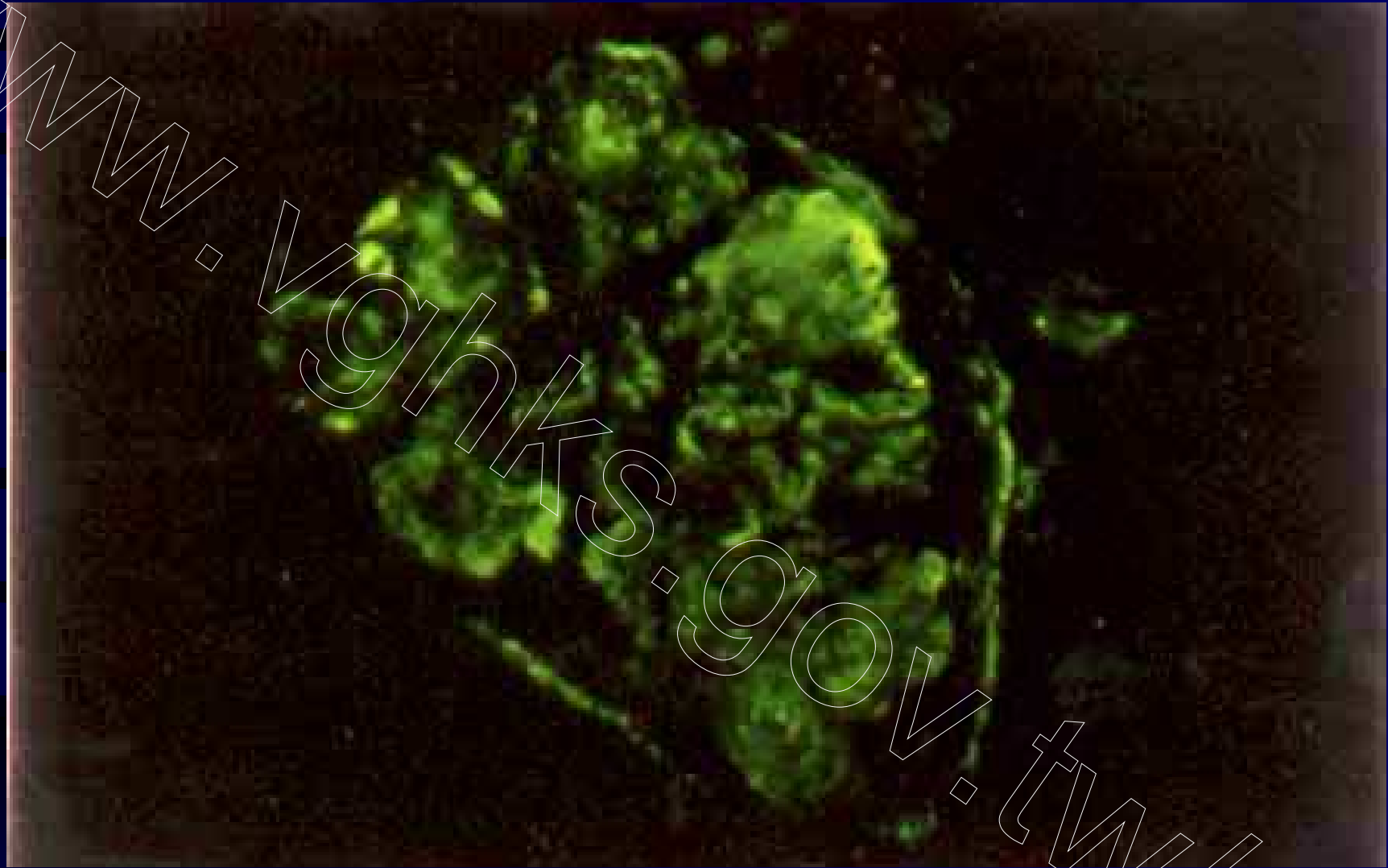

**Fig 13. Glomerular capillary wall and mesangial pattern, IF**



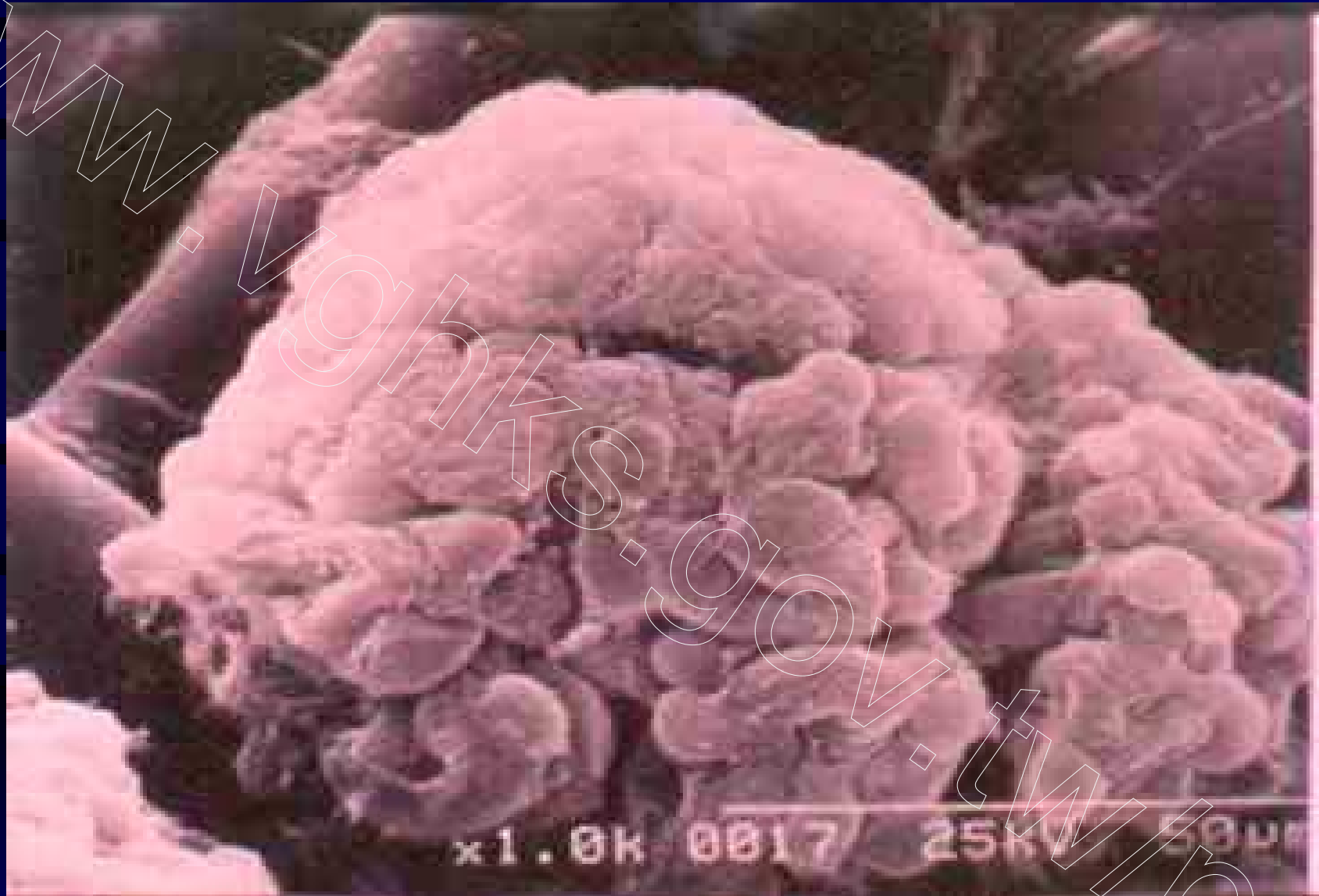

**Fig 14. Normal glomerulus, Scanning electron microscopy (SEM)**



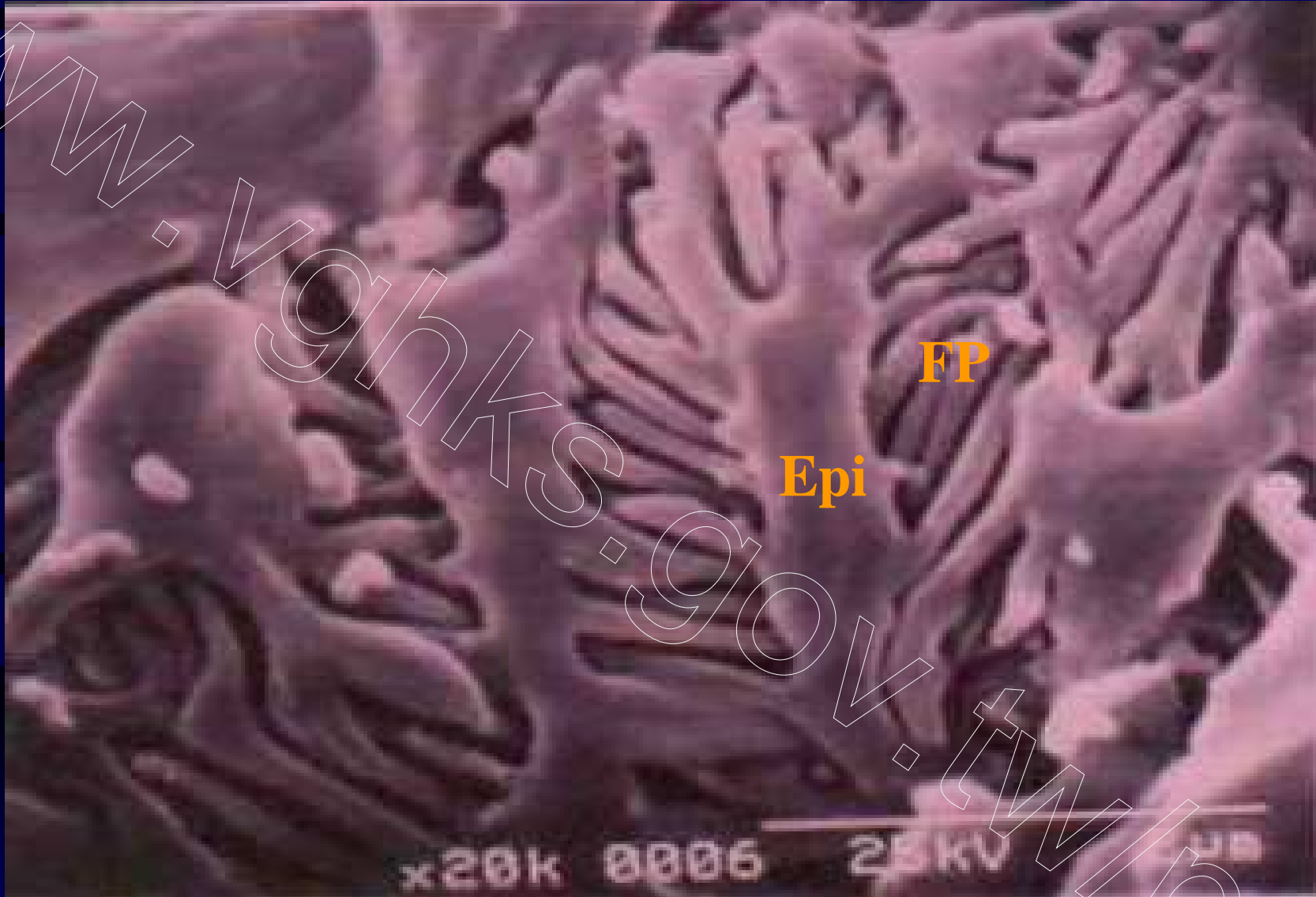

**Fig 15. Normal glomerulus, epithelial cells with foot processes, SEM**



**Fig 16. Normal glomerulus**



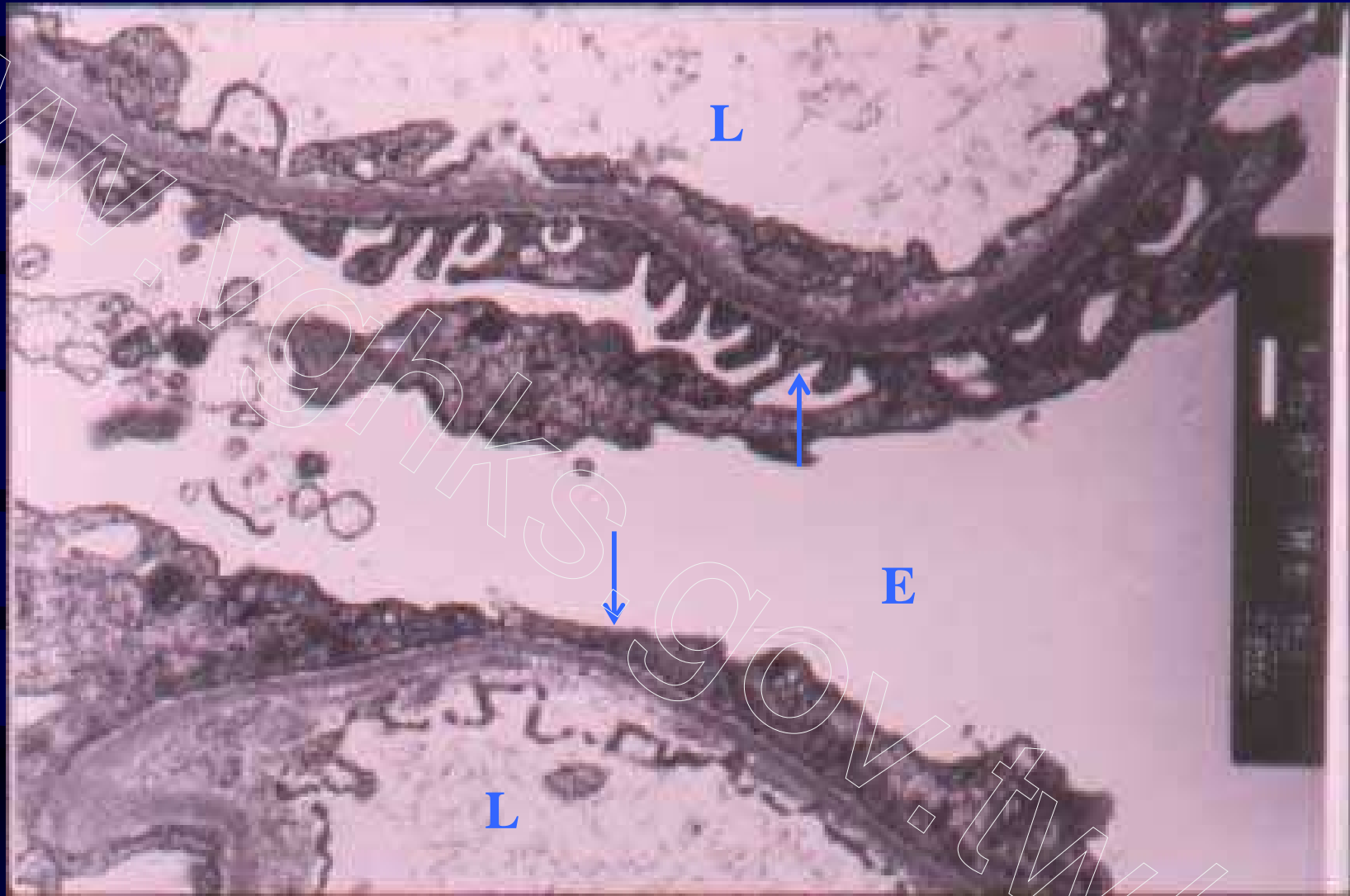

**Fig 17. Glomerulus, transmission electron microscopy (TEM), upper: preserved footprocess; lower, footprocess effacement.**



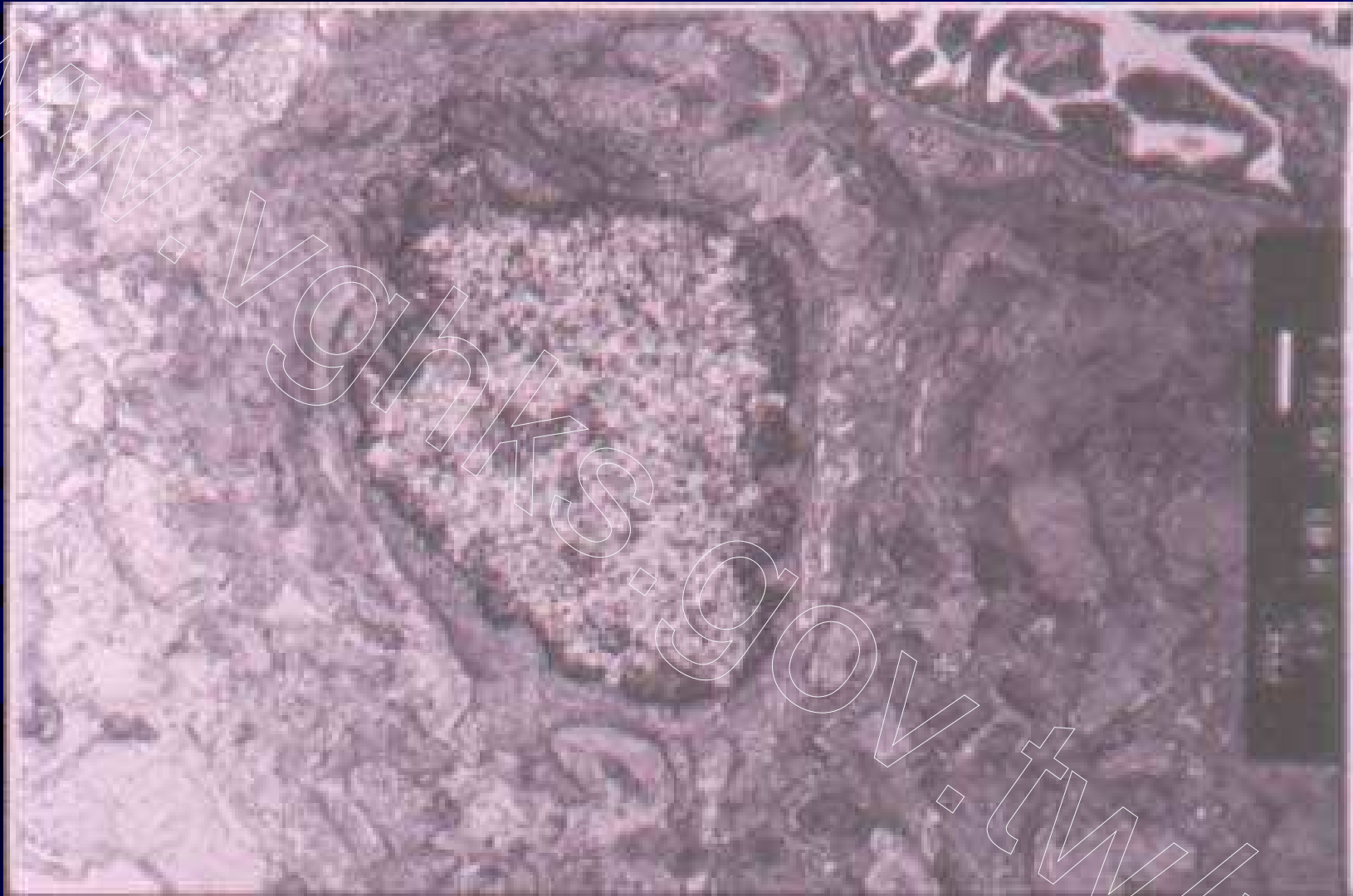

**Fig 18. Normal mesangium, TEM**



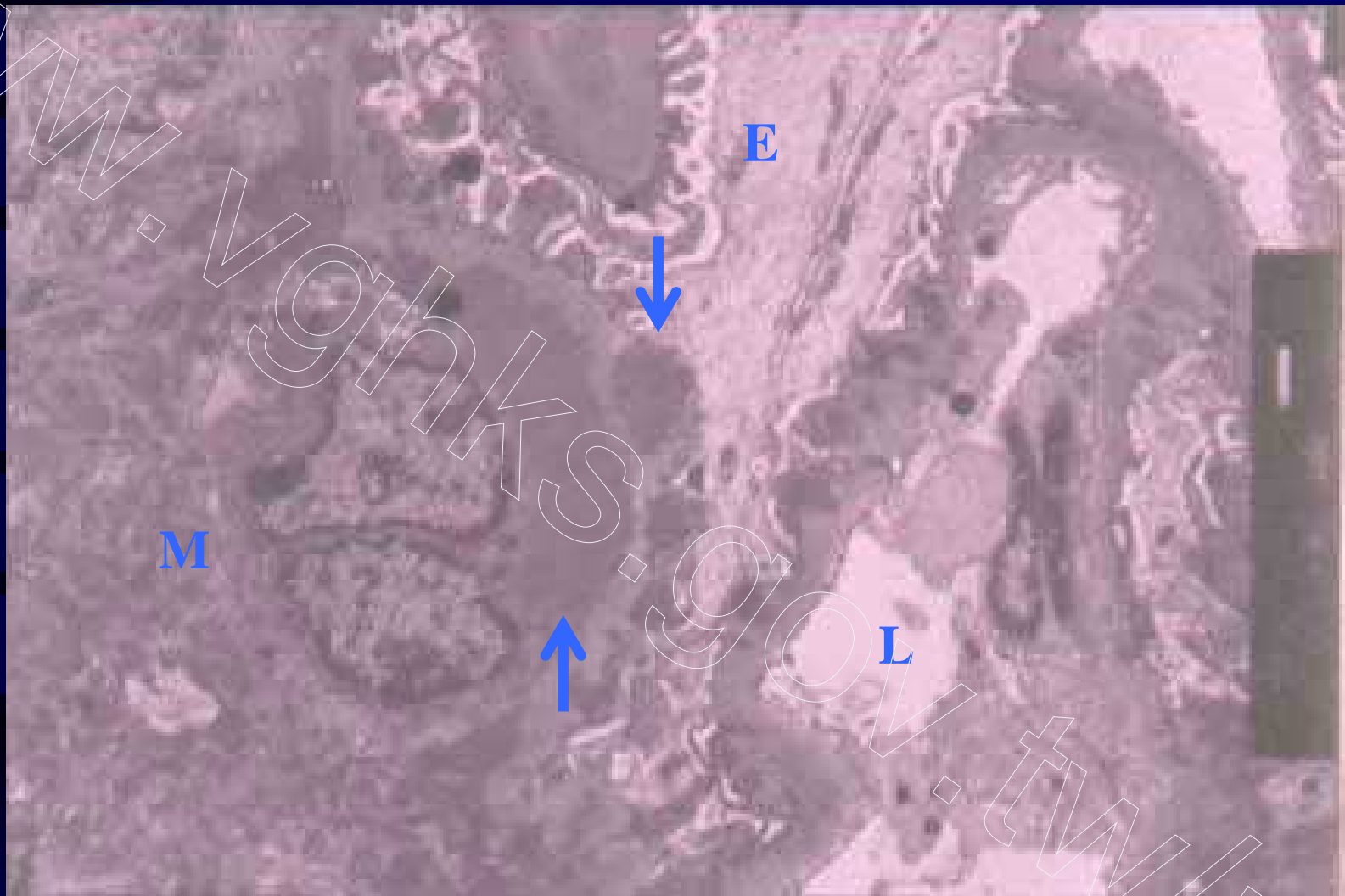

**Fig 19. Mesangial and subepithelial deposits, TEM**



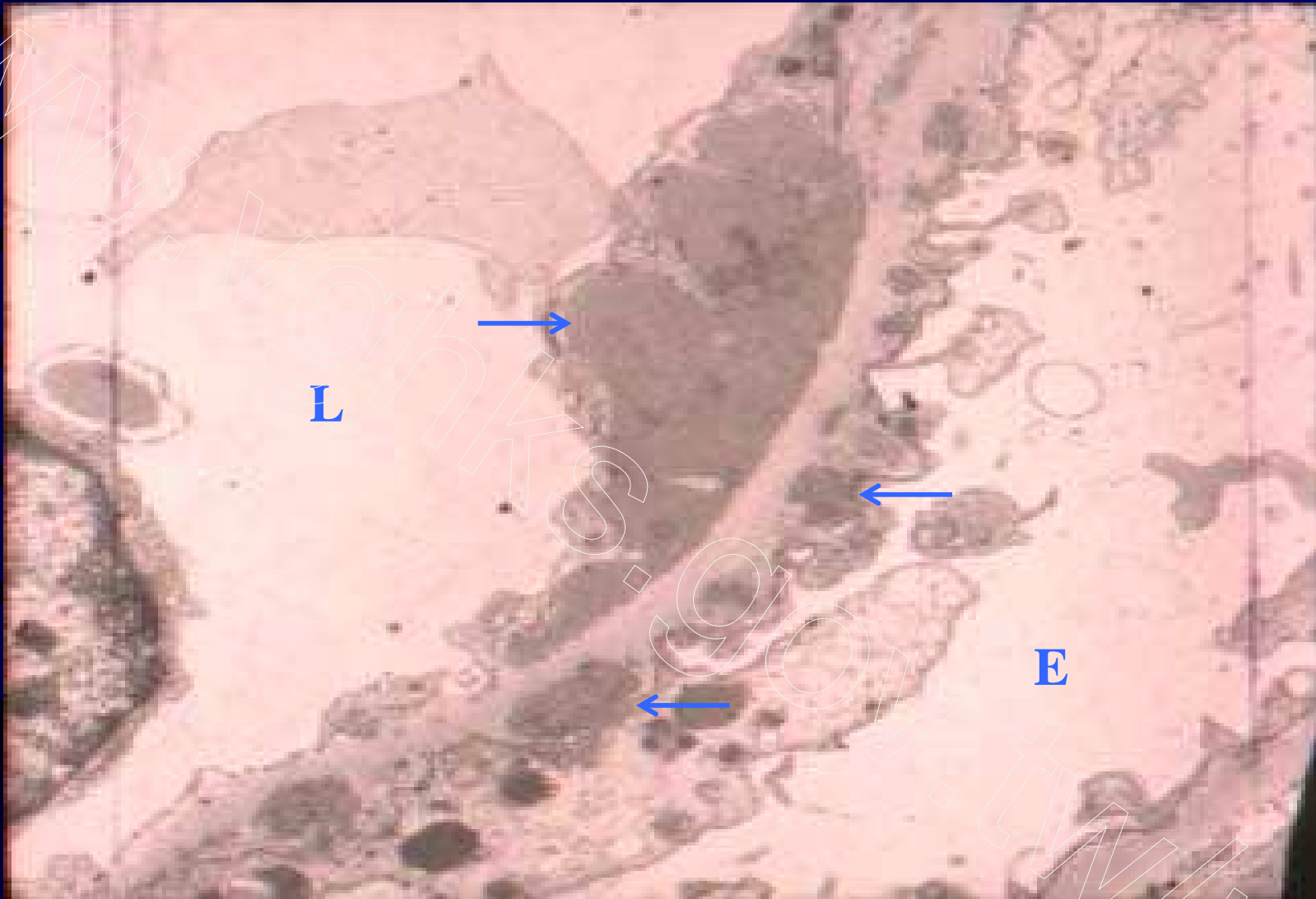

**Fig 20. Subepithelial and subendothelial deposits, TEM**