

Fig 61. Membranoproliferative GN, IgG, granular capillary wall and mesangial patten, IF

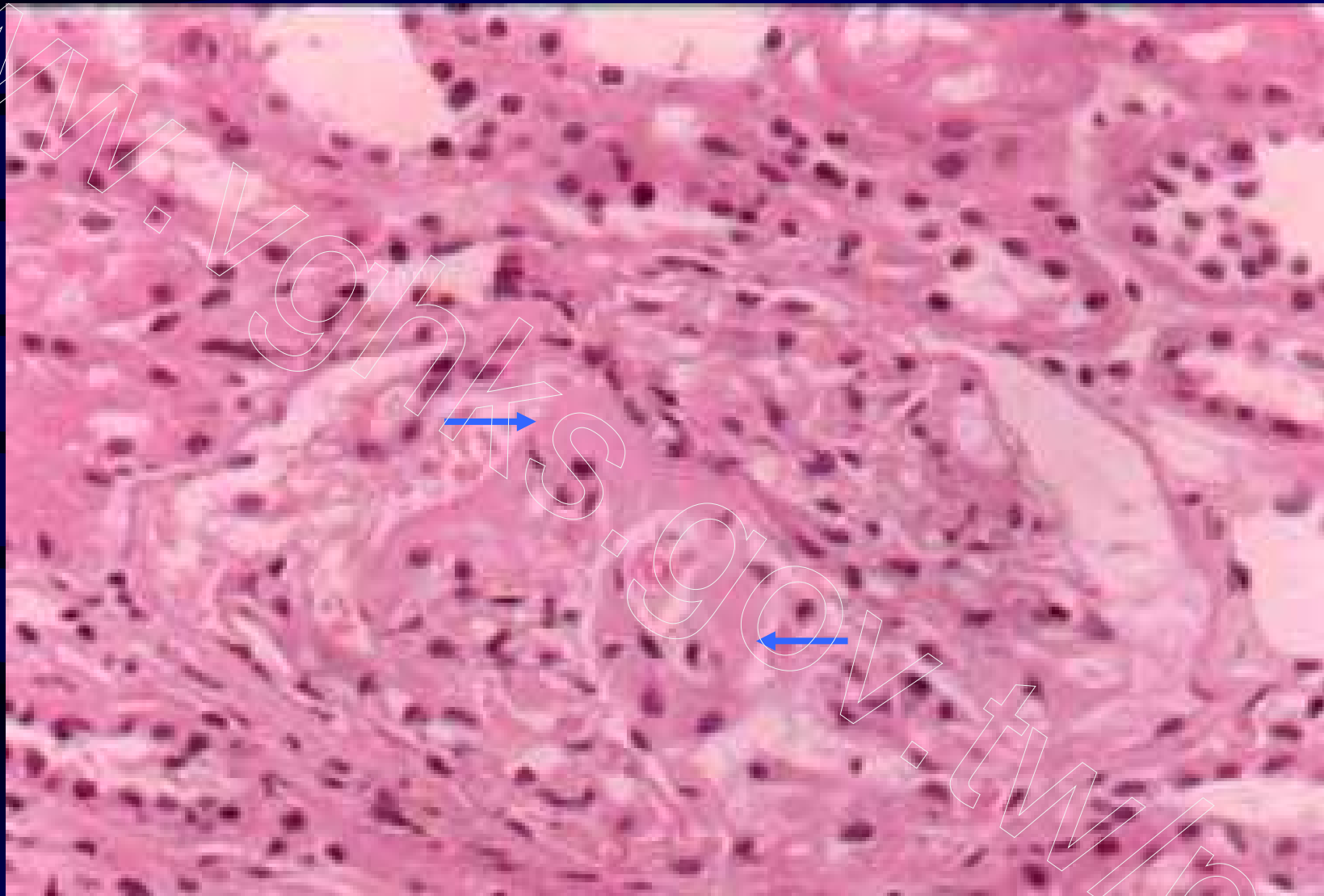

Fig 62. Amyloidosis, amyloid deposit with mesangial expansion, H&E

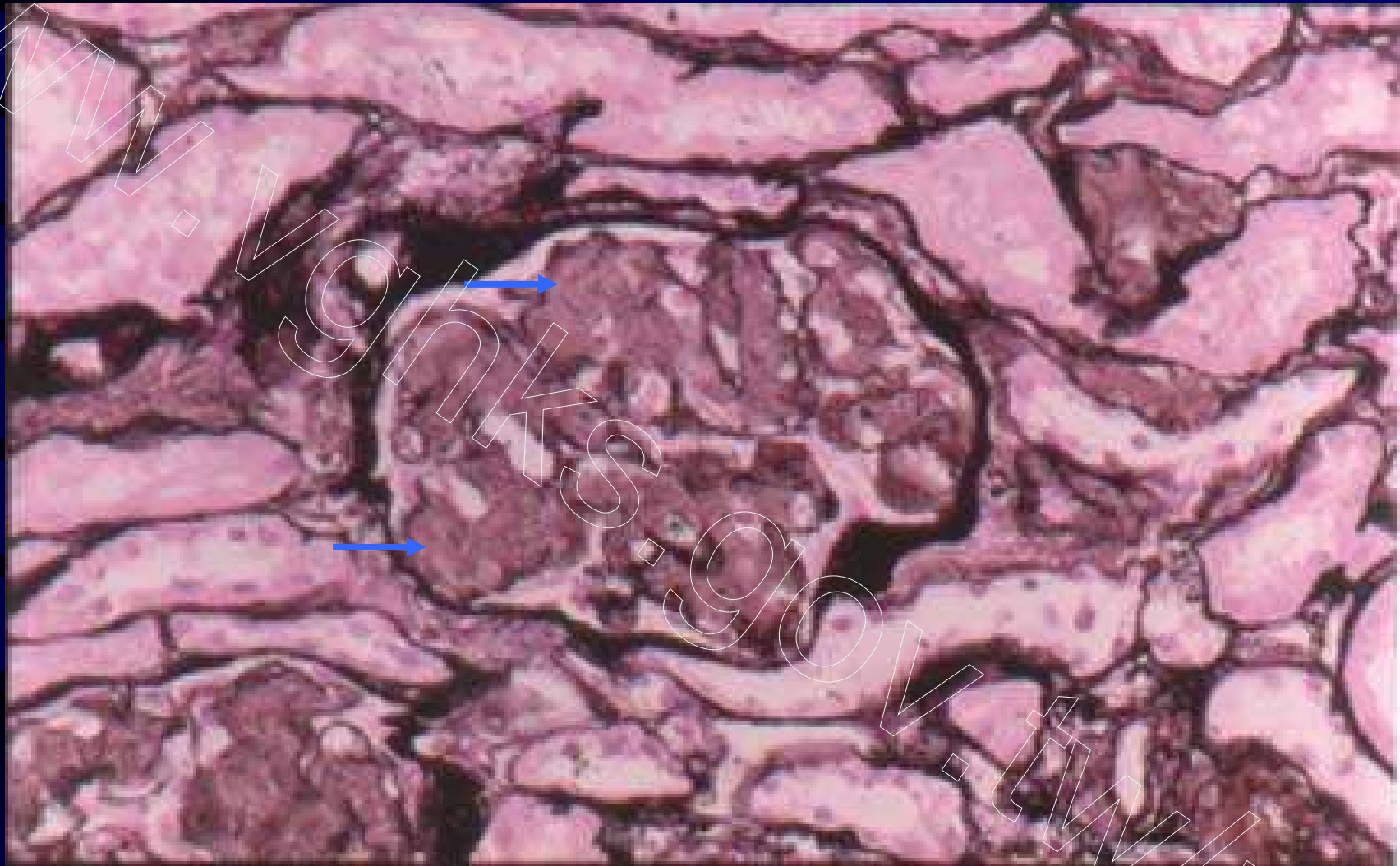

Fig 63. Amyloidosis, pale silver staining, PASM

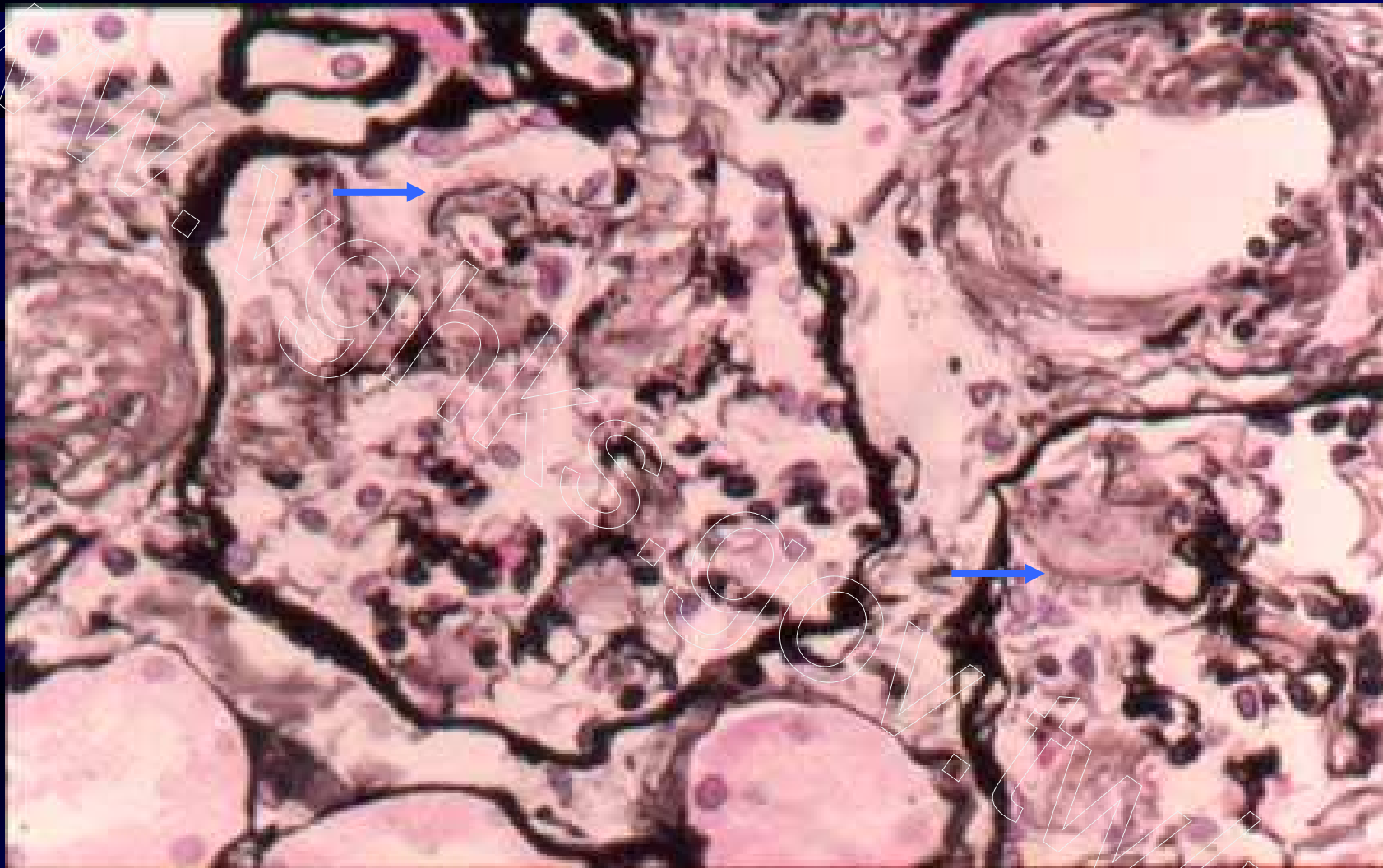

Fig 64. Amyloidosis, pale silver staining and brush on glomerular capillary wall, PASM



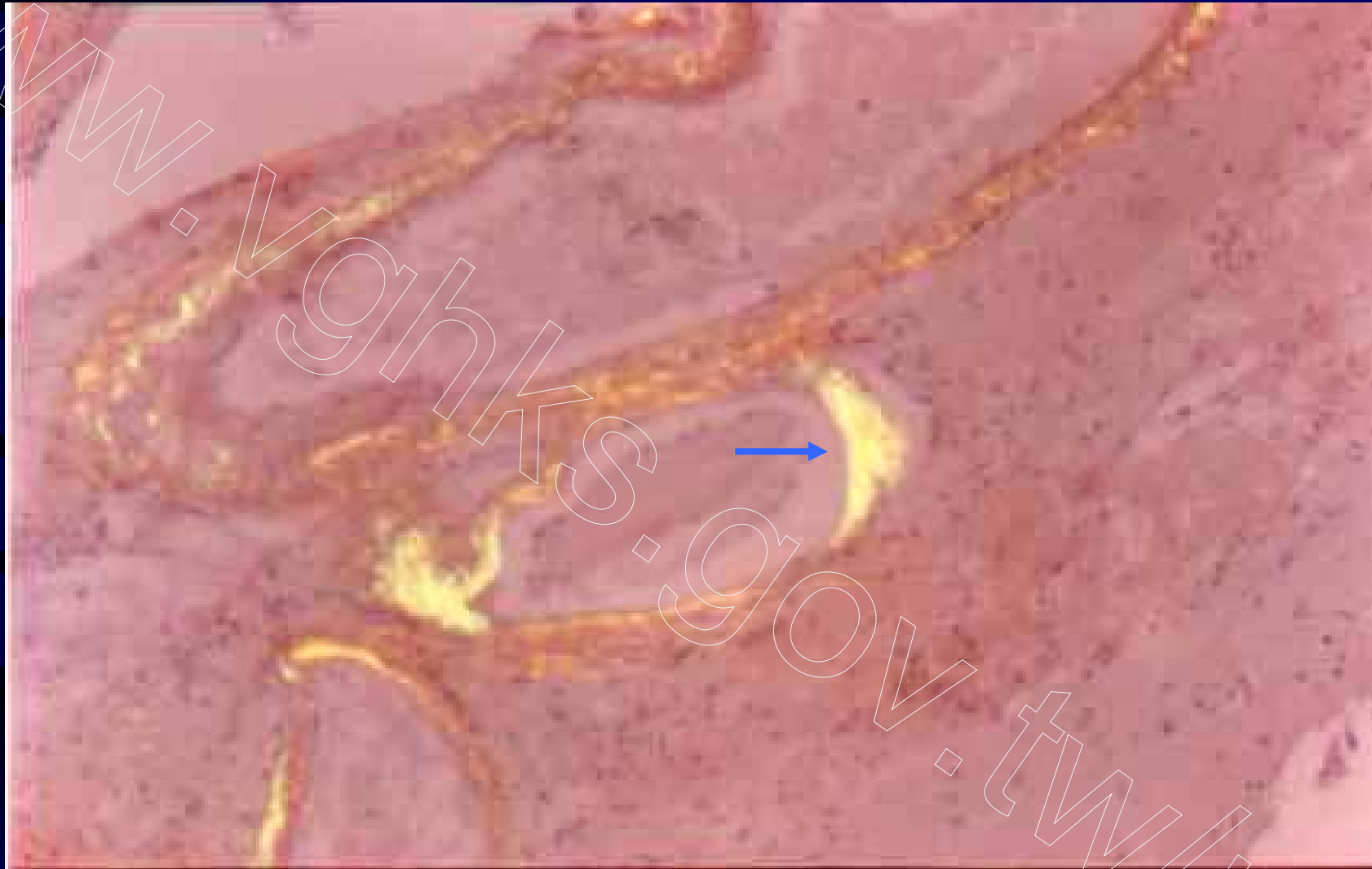

Fig 65. Amyloidosis, blood vessels, Congo red, apple-green birefringence, polarized lens



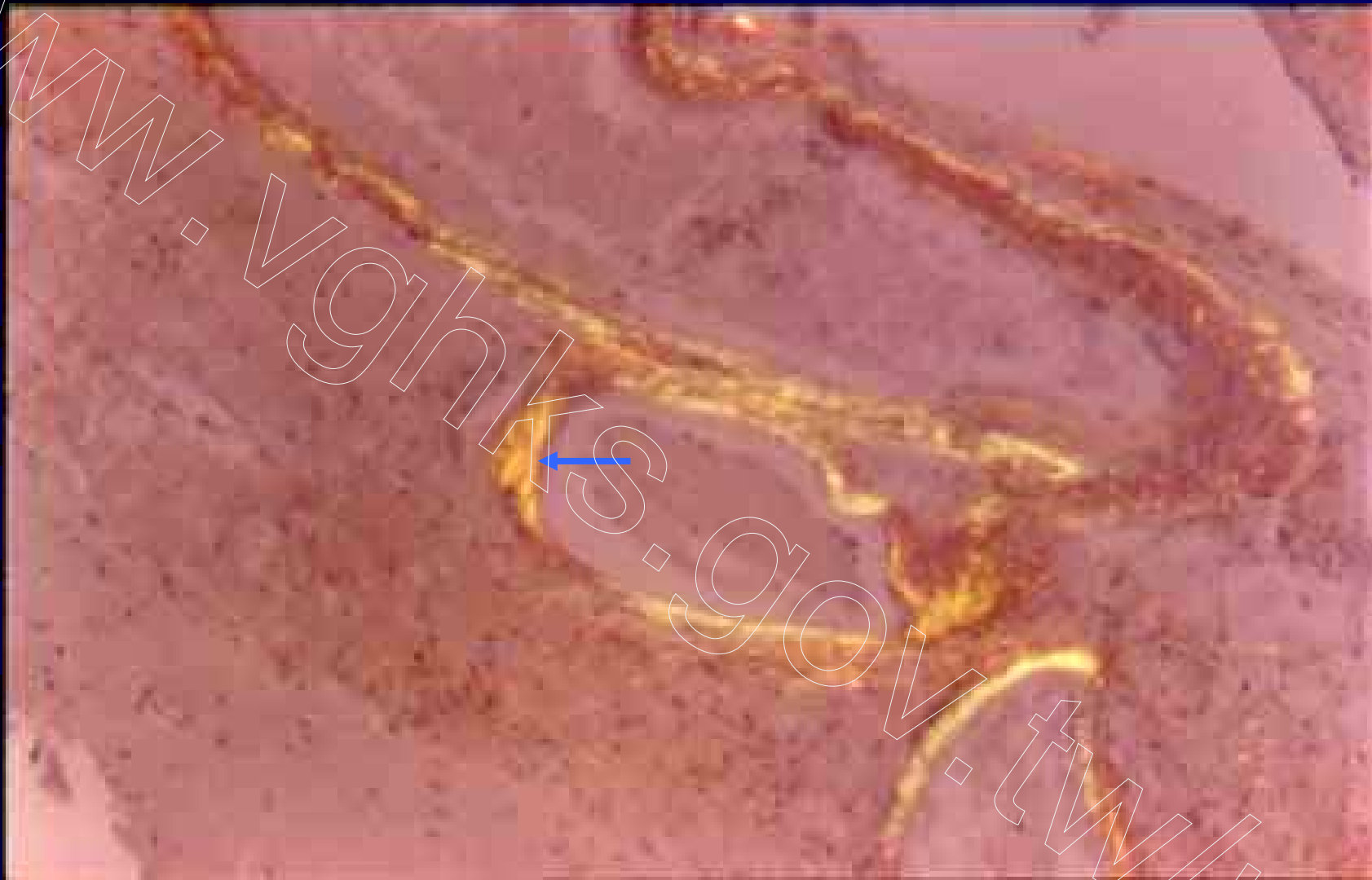

Fig 66. Amyloidosis, blood vessels, Congo red, apple-green birefringence, polarized lens



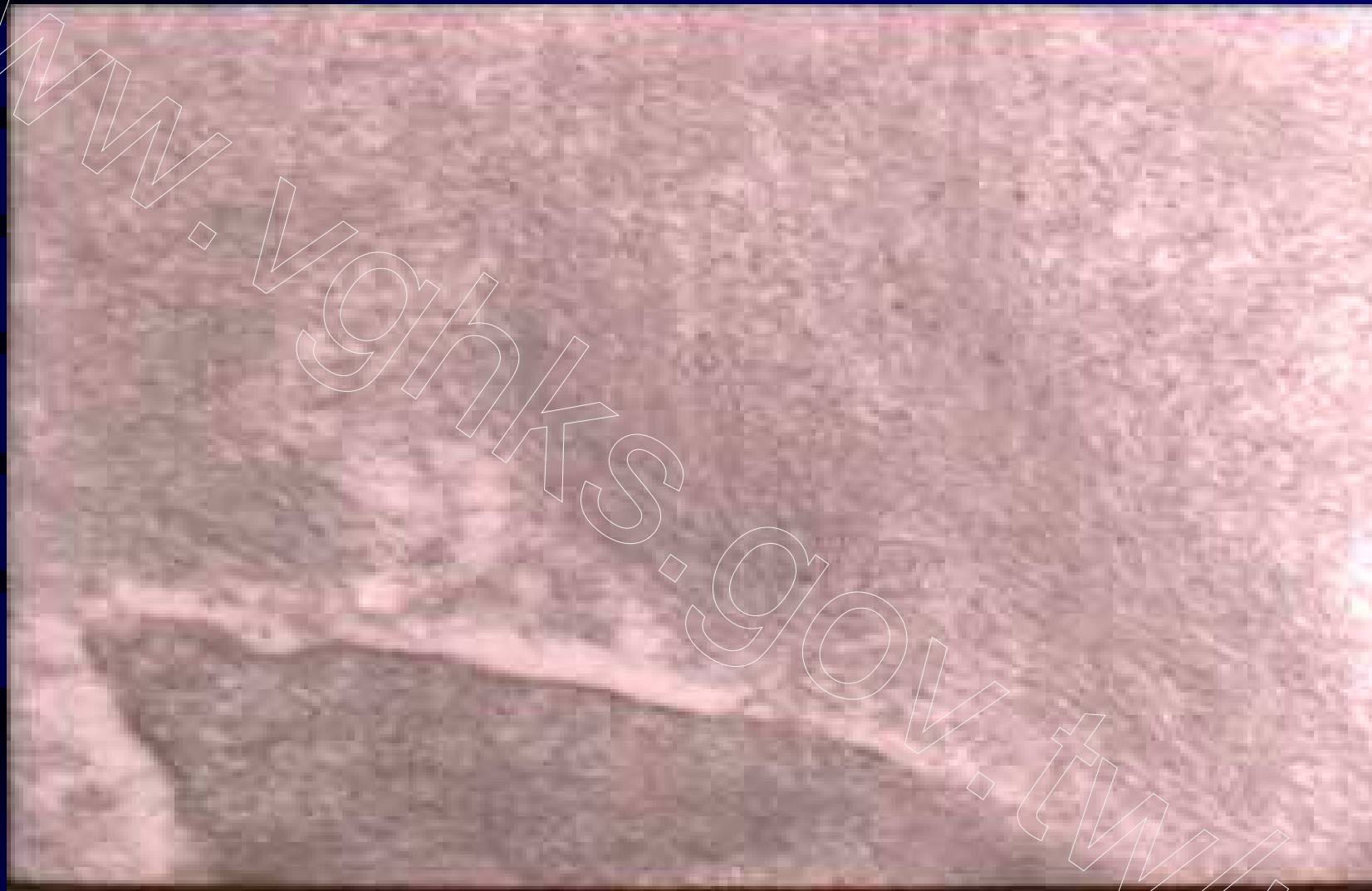

Fig 67. Amyloidosis, fibrillar structure, TEM

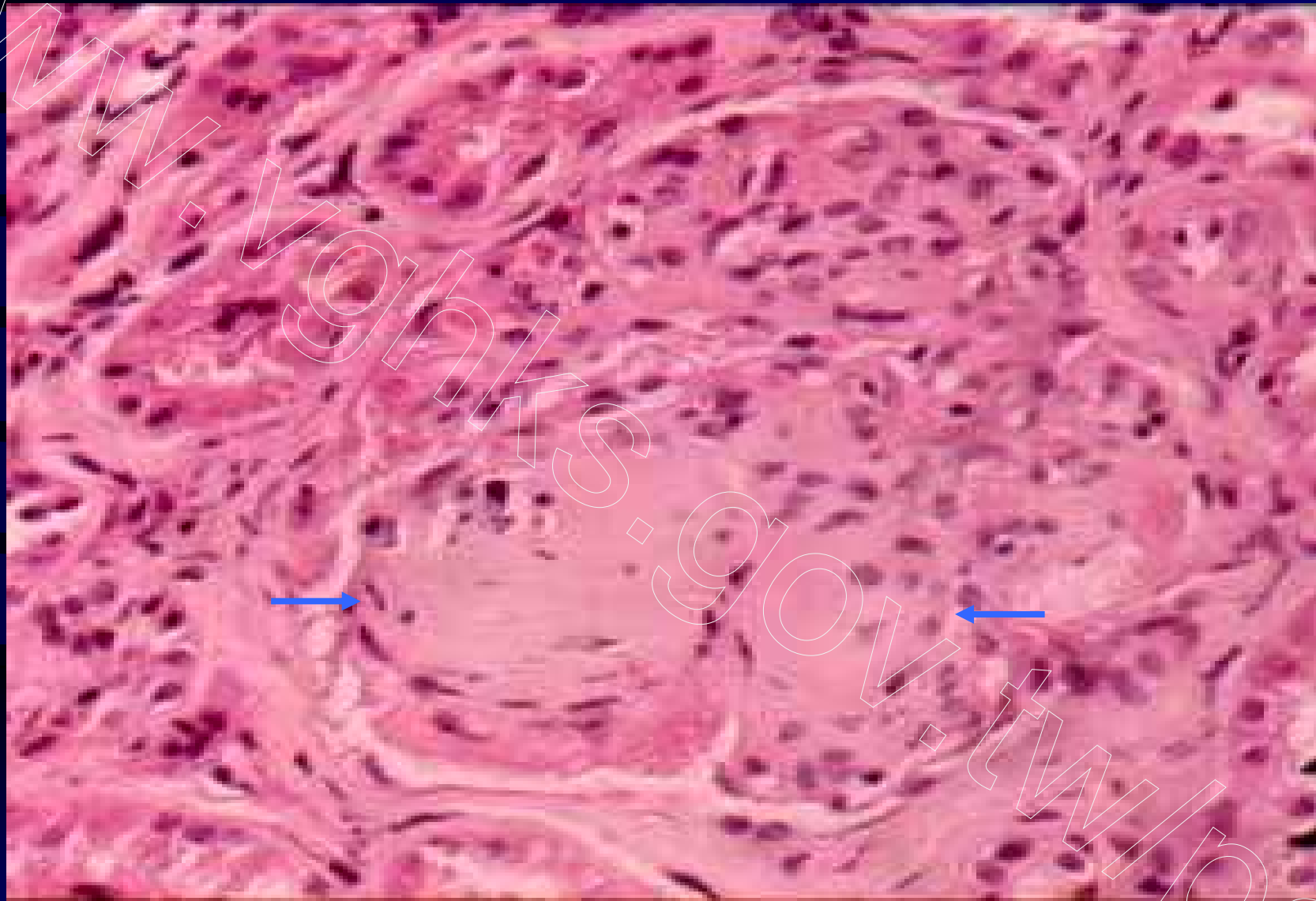

Fig 68. Diabetic glomerulopathy, Kimmelstiel-Wilson nodule, H&E



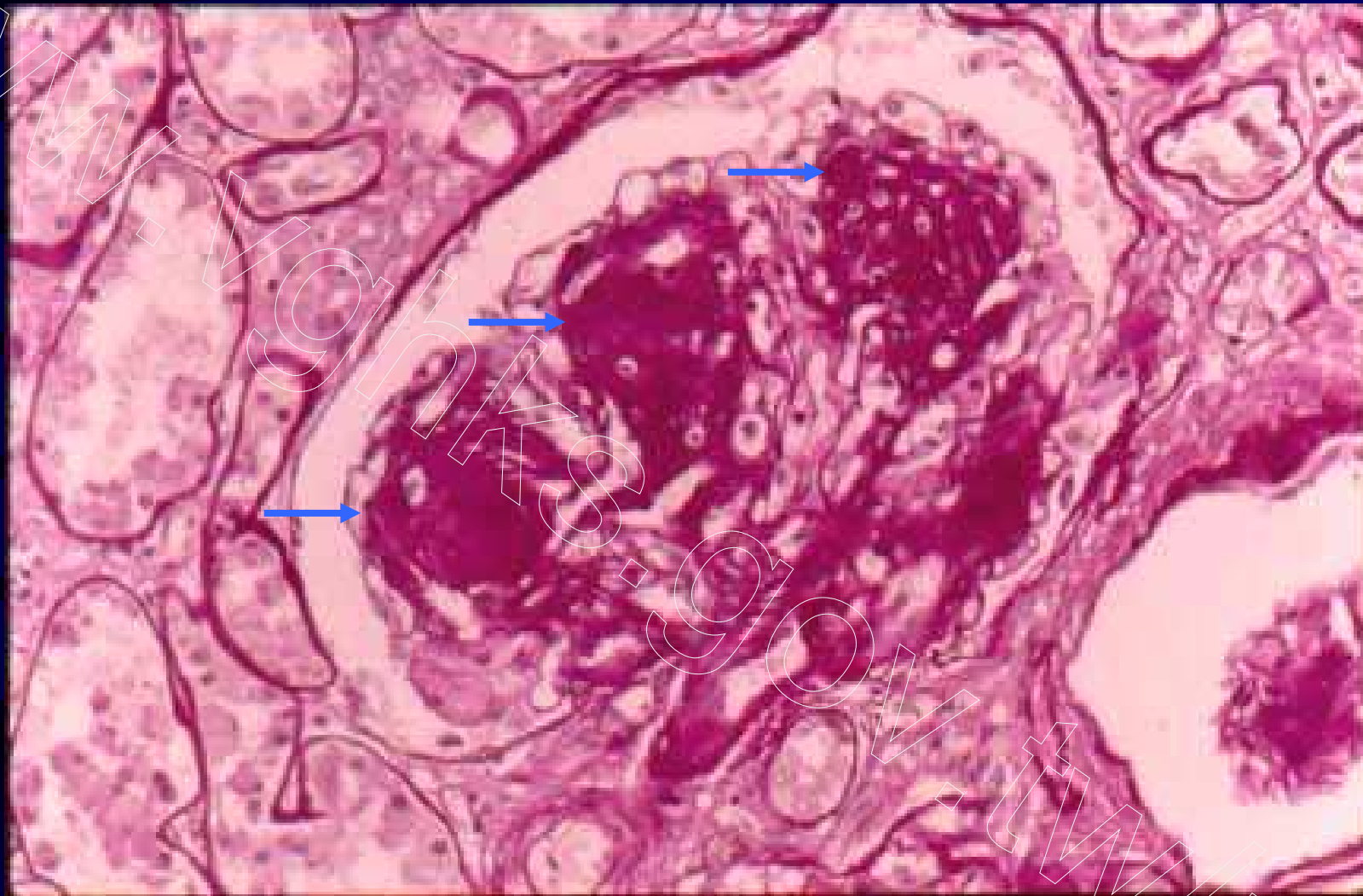

Fig 69. Diabetic glomerulopathy, Kimmelstiel-Wilson nodule, PAS



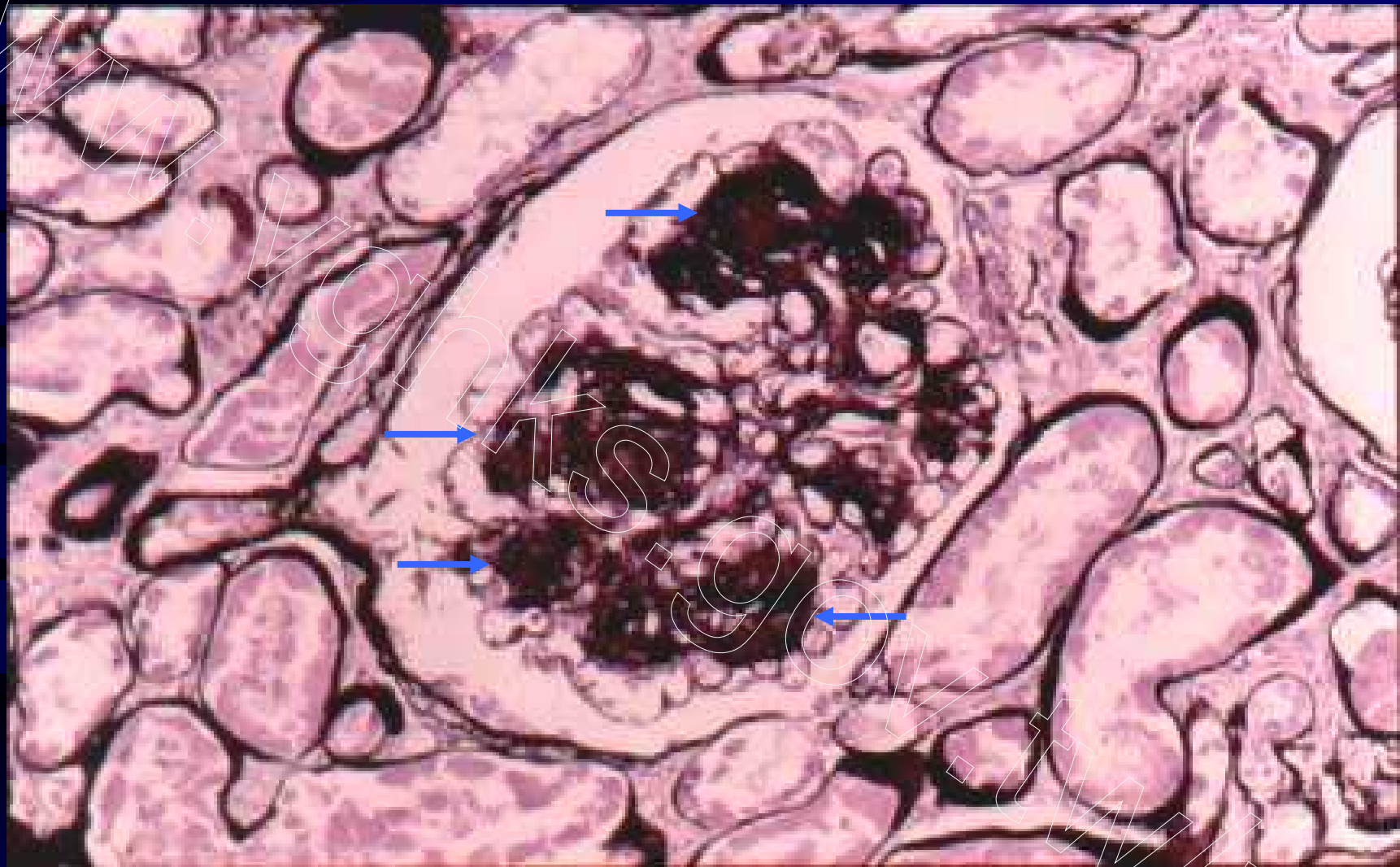

Fig 70. Diabetic glomerulopathy, Kimmelstiel-Wilson nodule, PASM